

QuadroStarPRO^{GREEN} (532 nm)

Telangiectasia



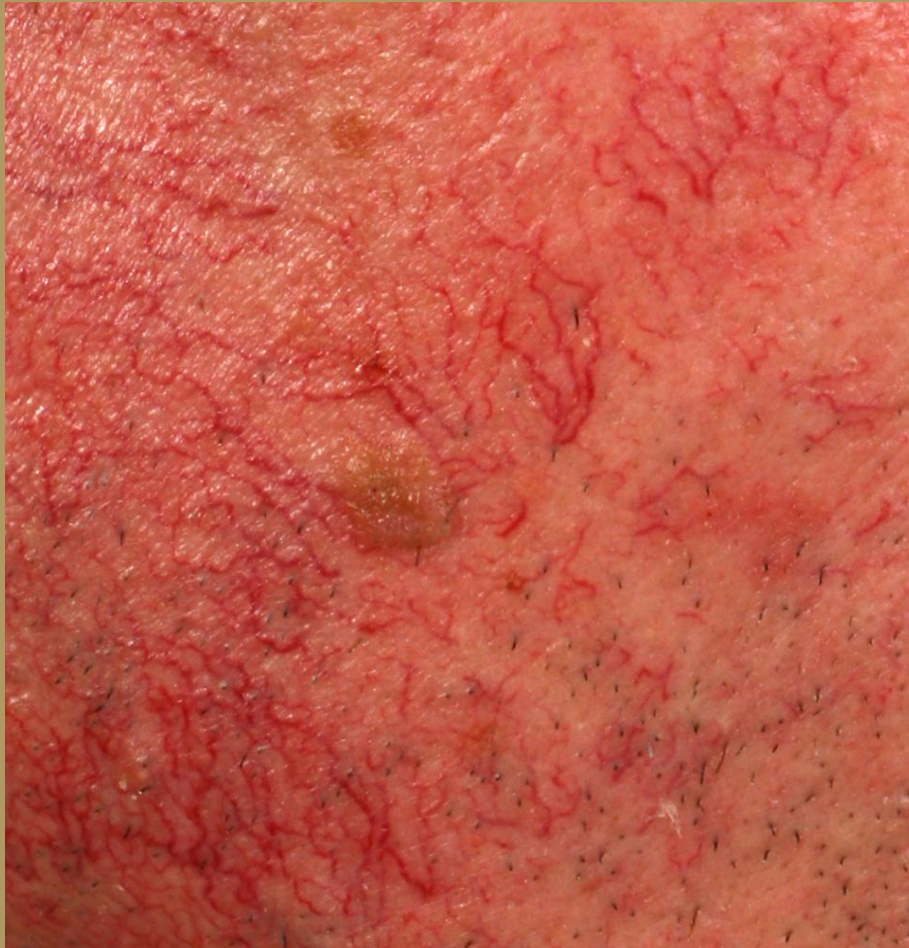

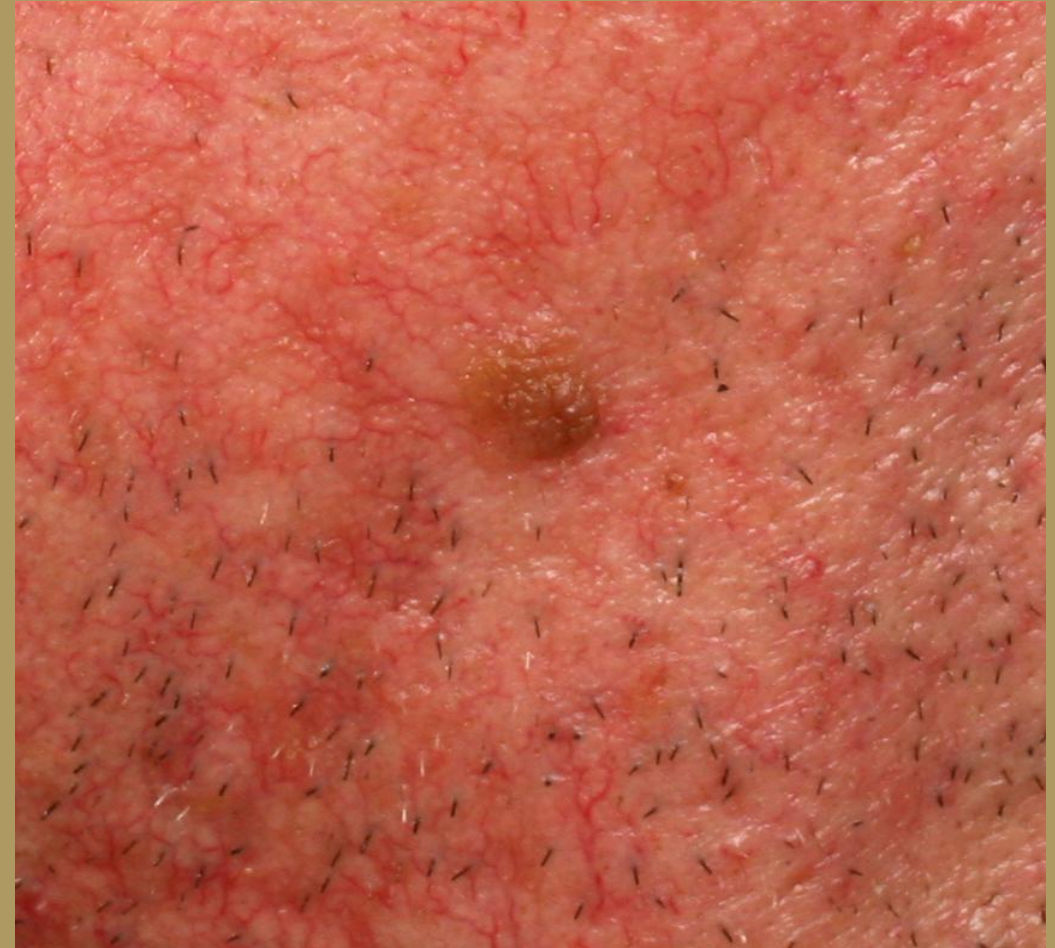

Telangiectasia



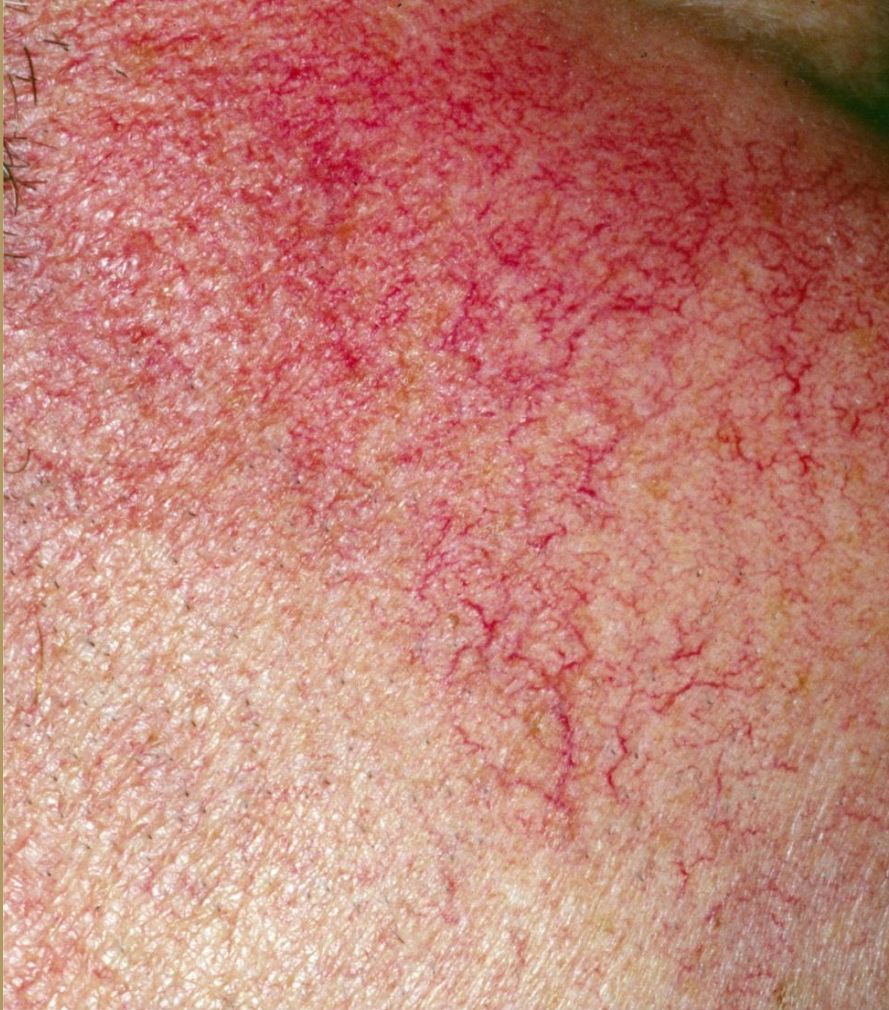

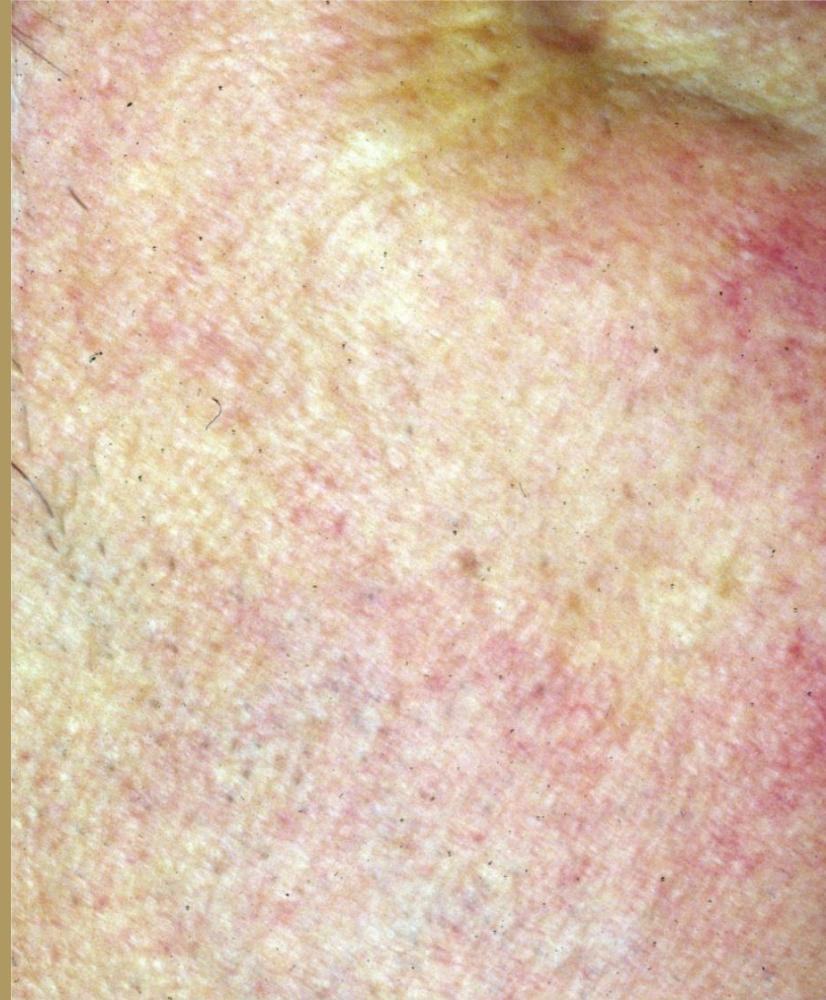

Telangiectasia



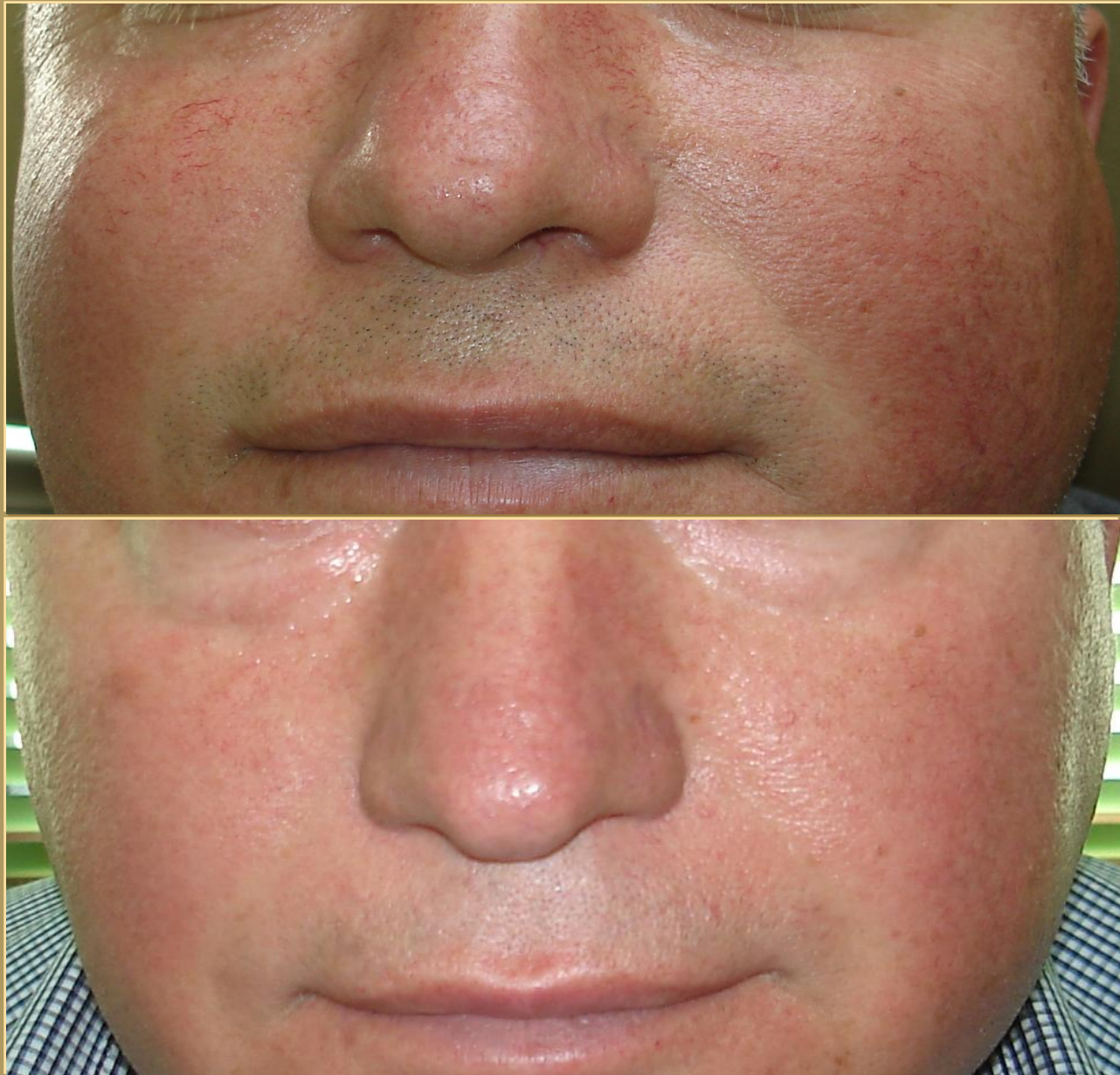

© Dr. Abror Shermatov, Tashkent, Uzbekistan

QSPRO 006 1114

Telangiectasia



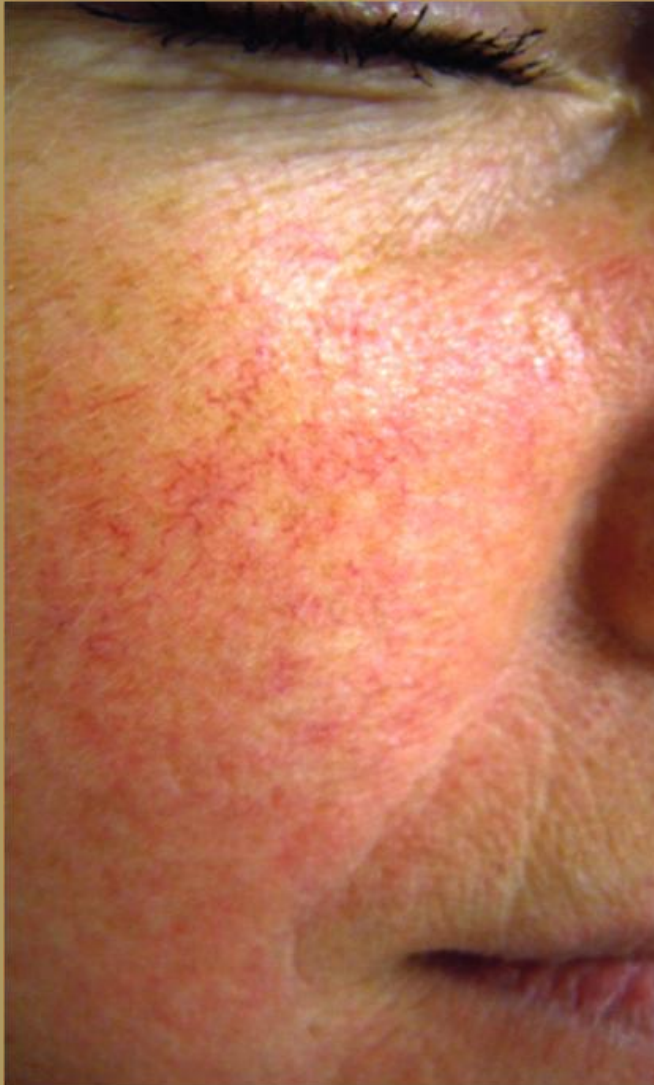

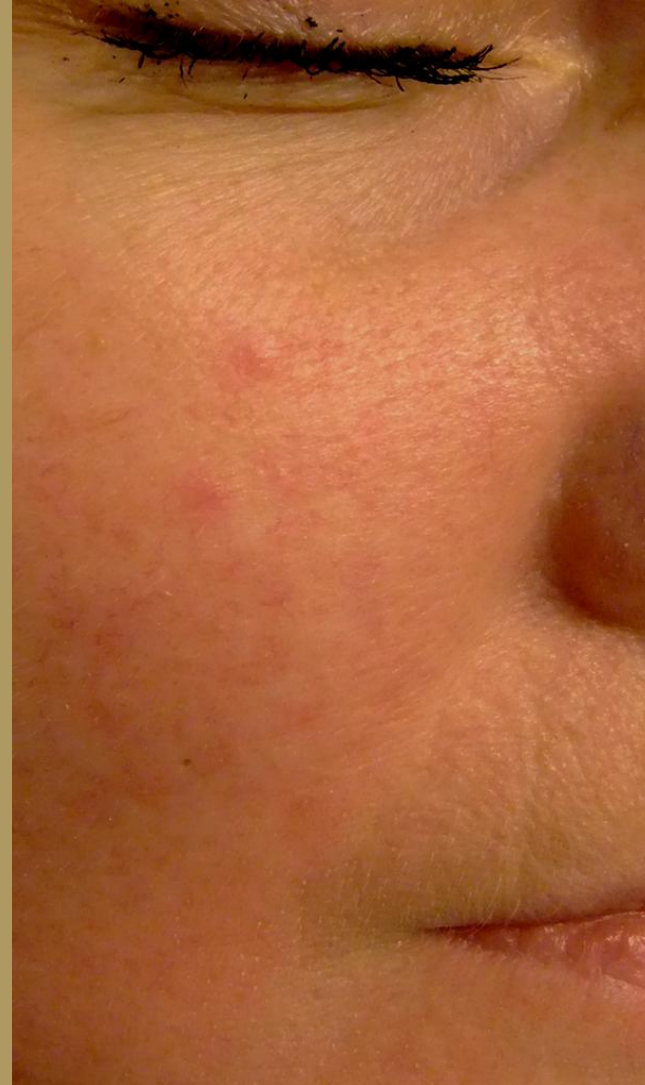

Hemangioma



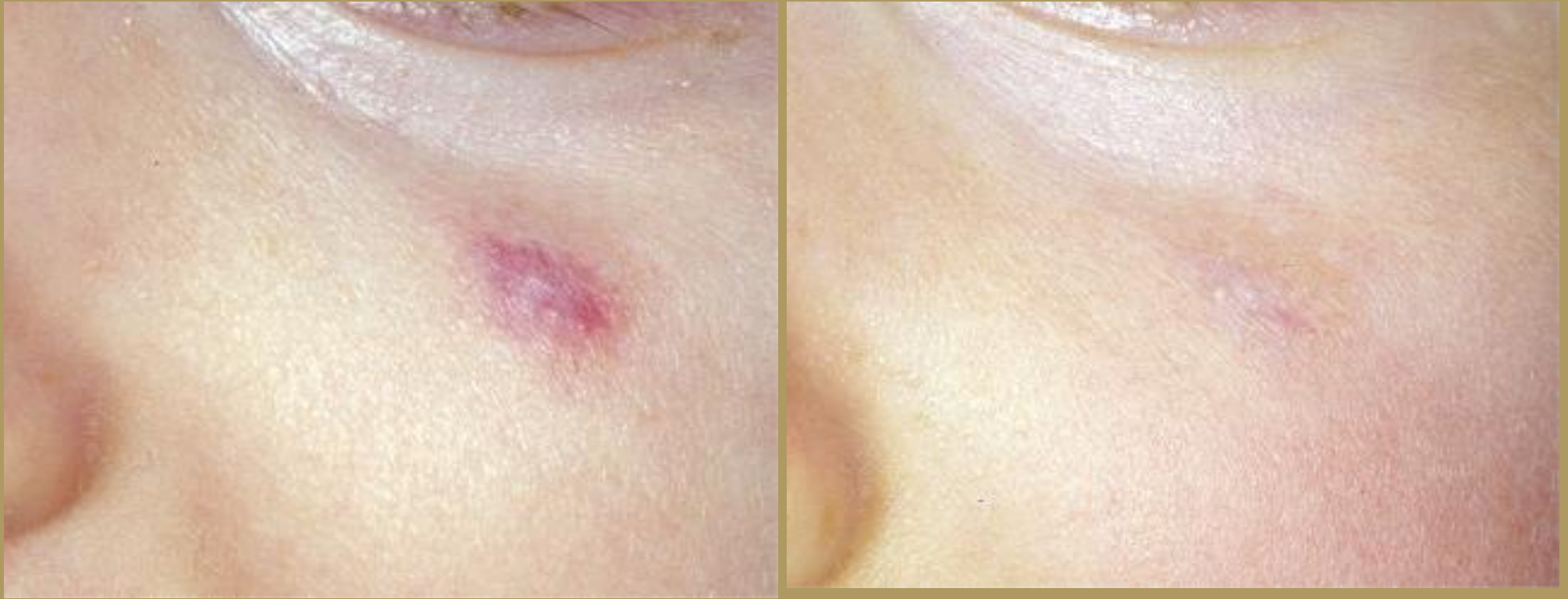

Nevus flammeus



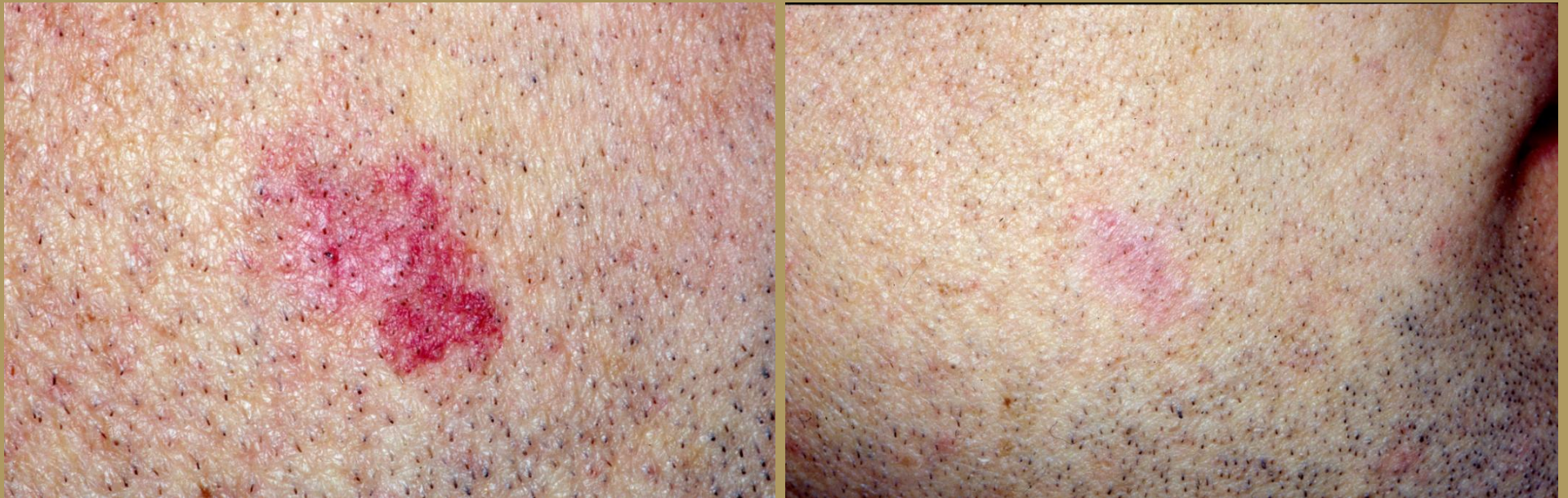

Nevus flammeus



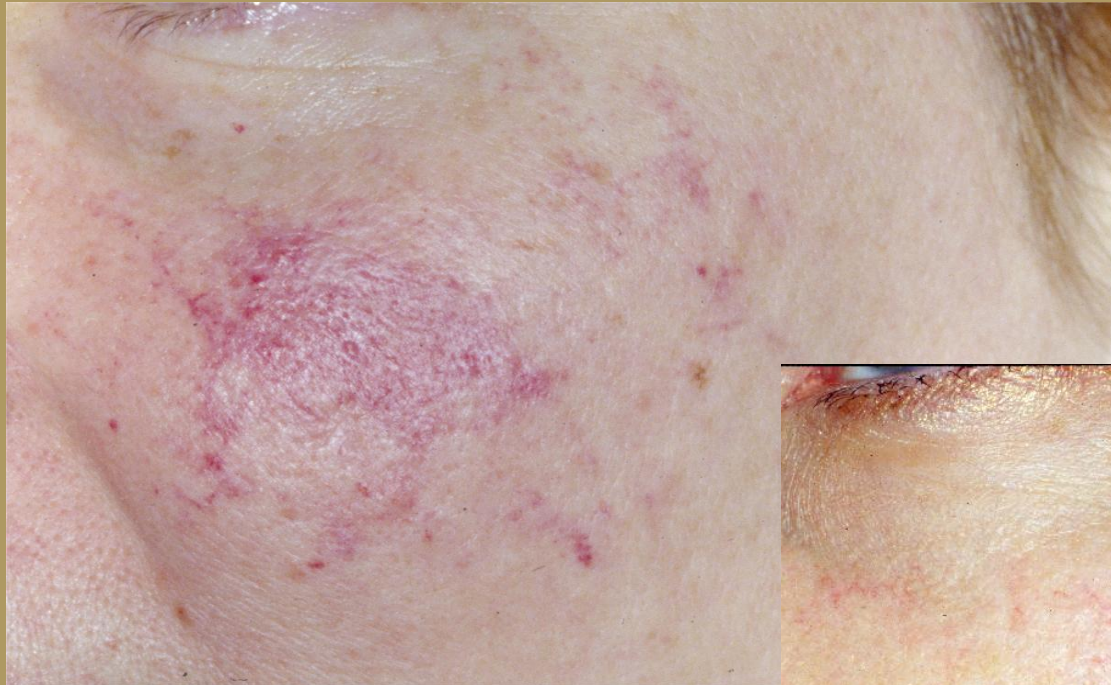

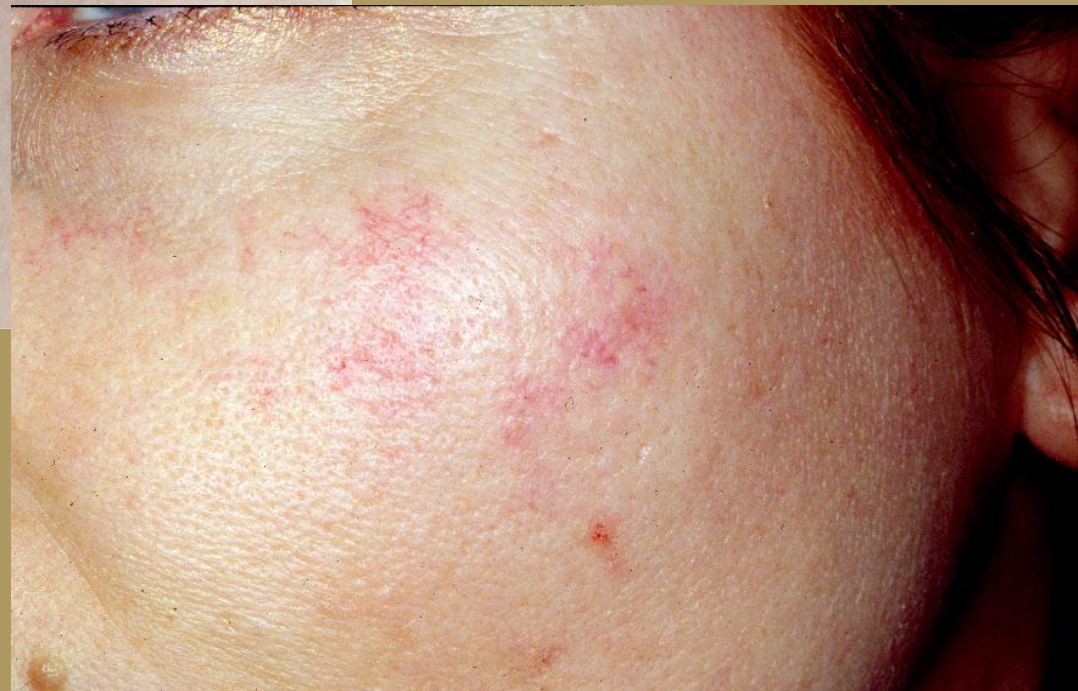

Nevus flammeus



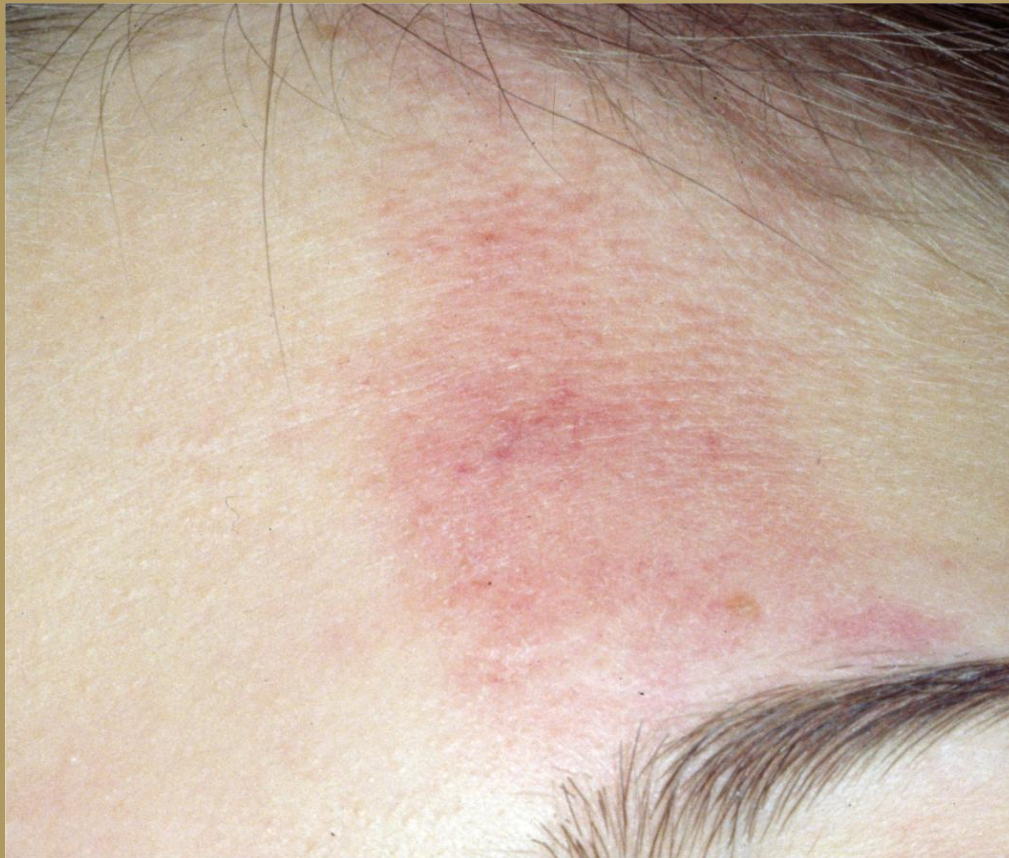

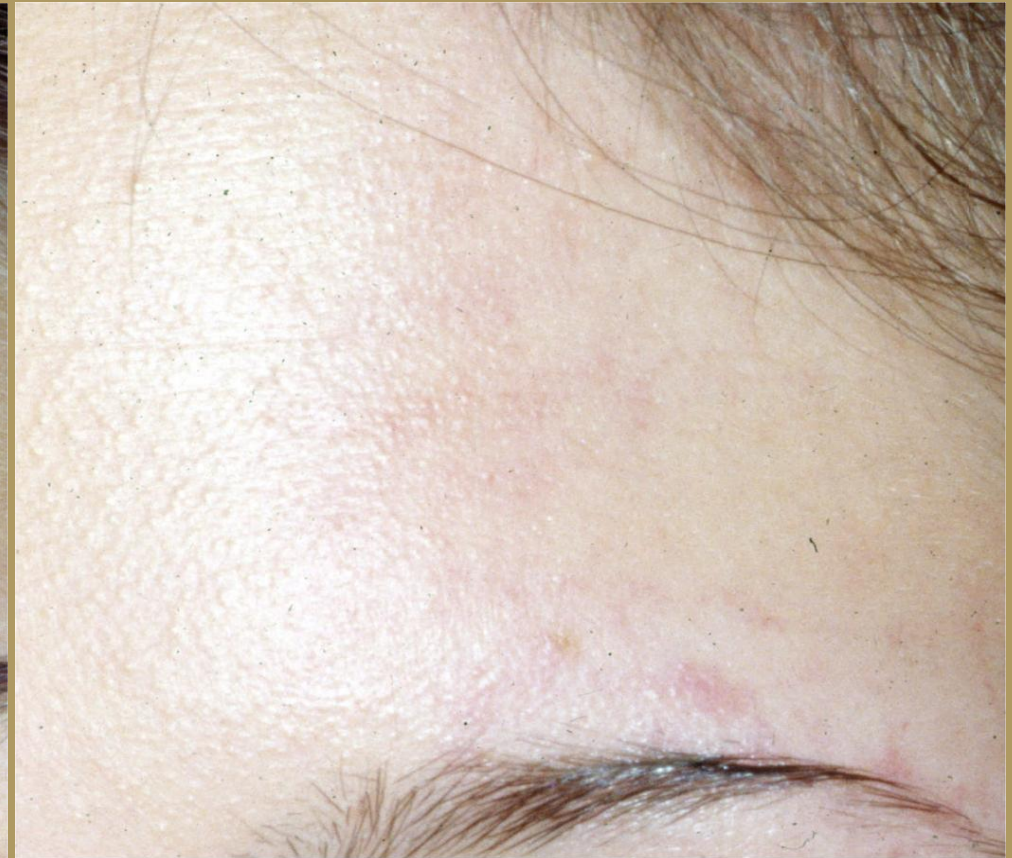

Venous lake



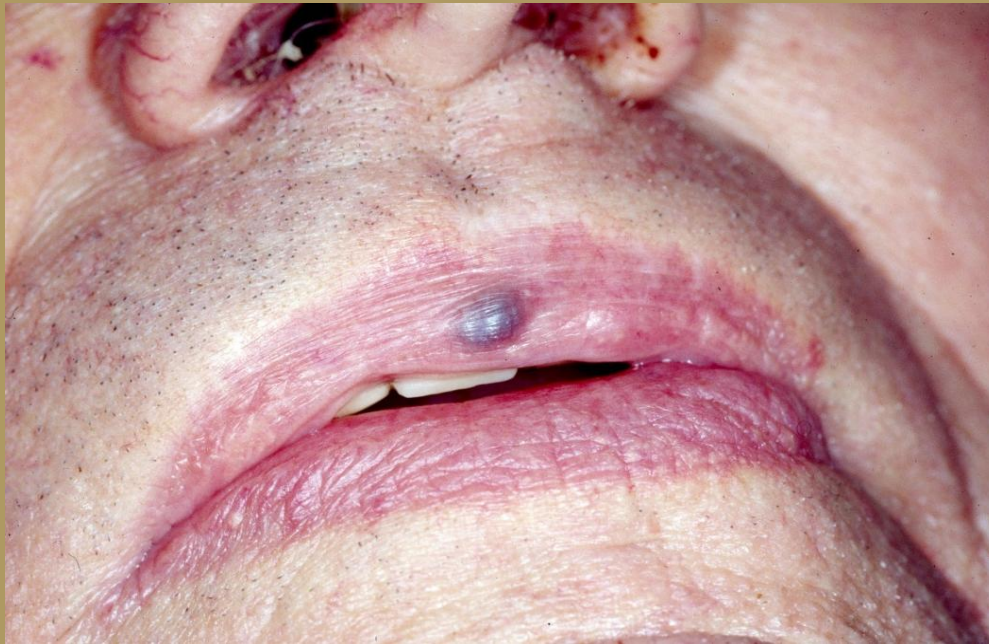

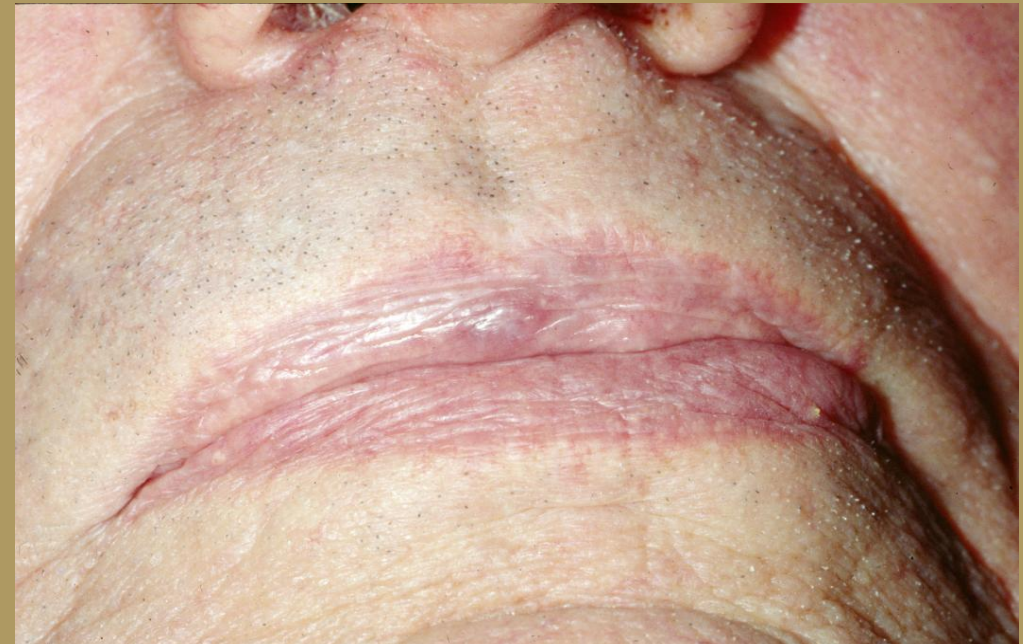

Wart



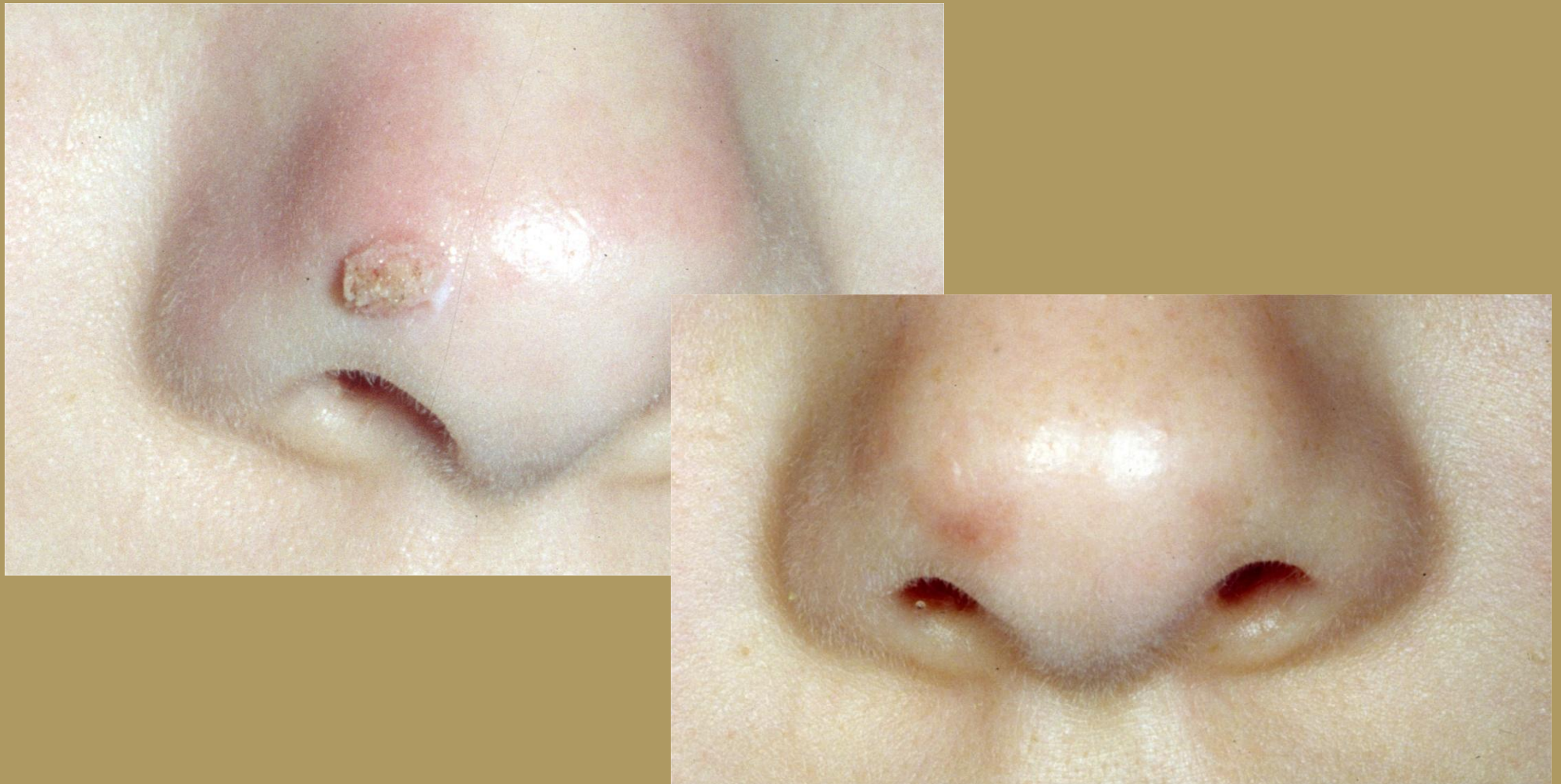

Dorsal cyst



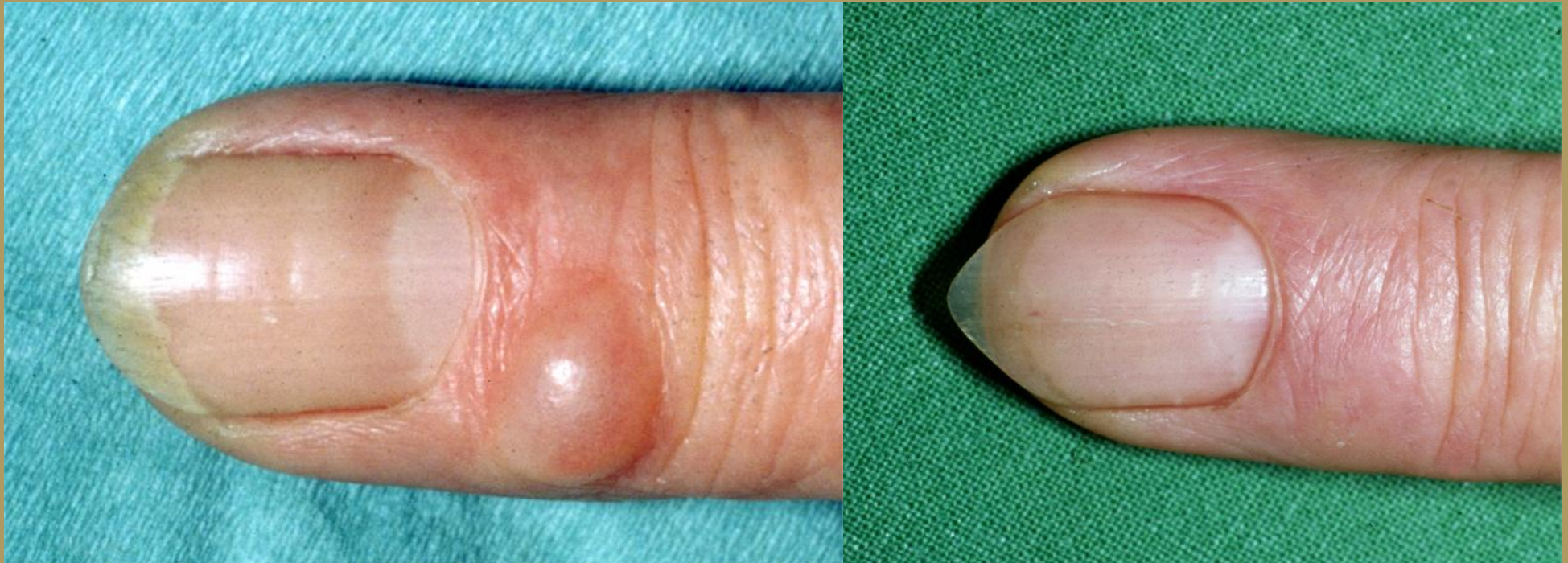

Copyright © Asclepion Laser Technologies GmbH.

All rights reserved.

Asclepion Laser Technologies GmbH

Brüsseler Str. 10 | 07747 Jena | Germany

www.aclepion.com

